

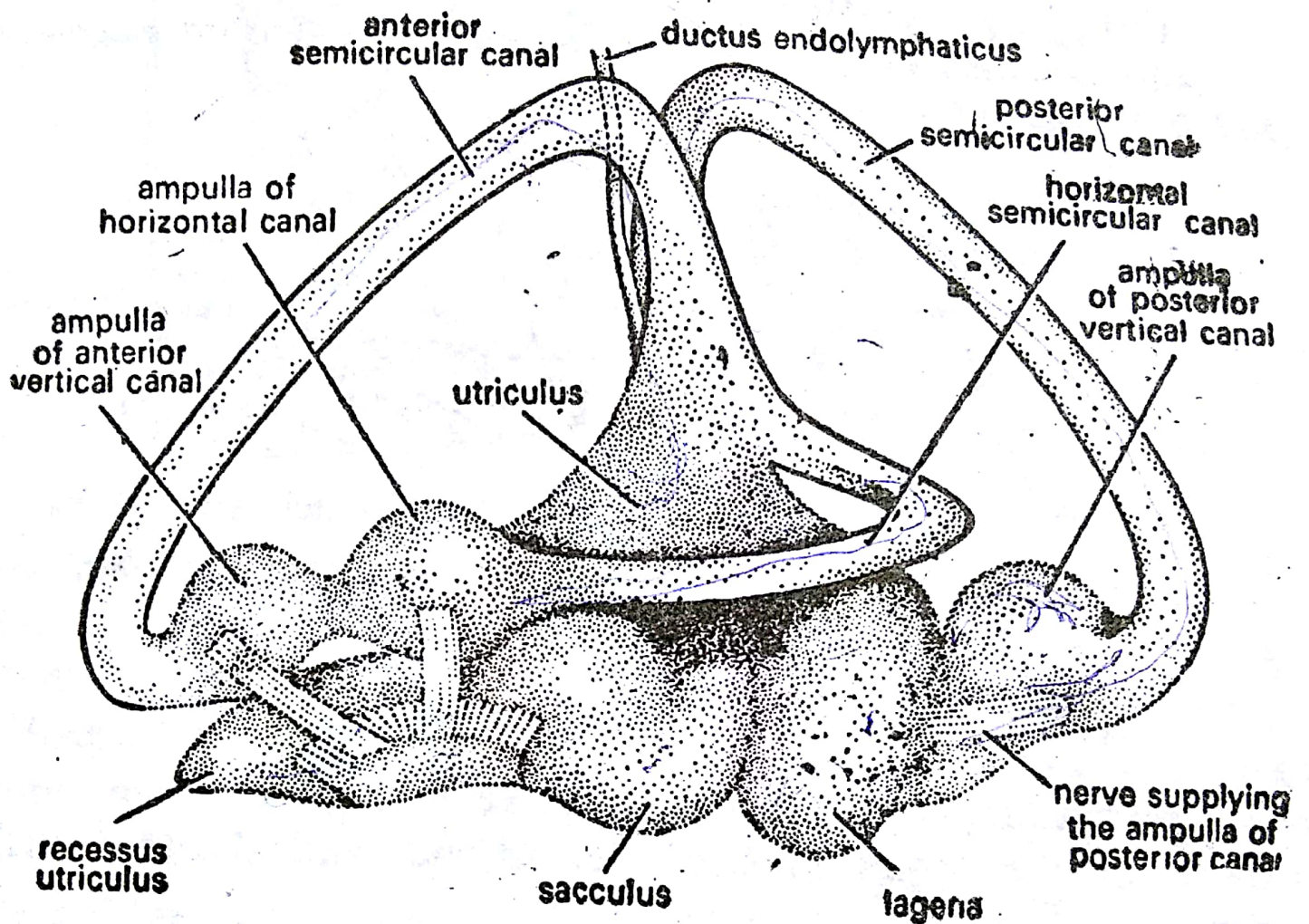


Fig. 9. Internal ear of *Scoliodon*.

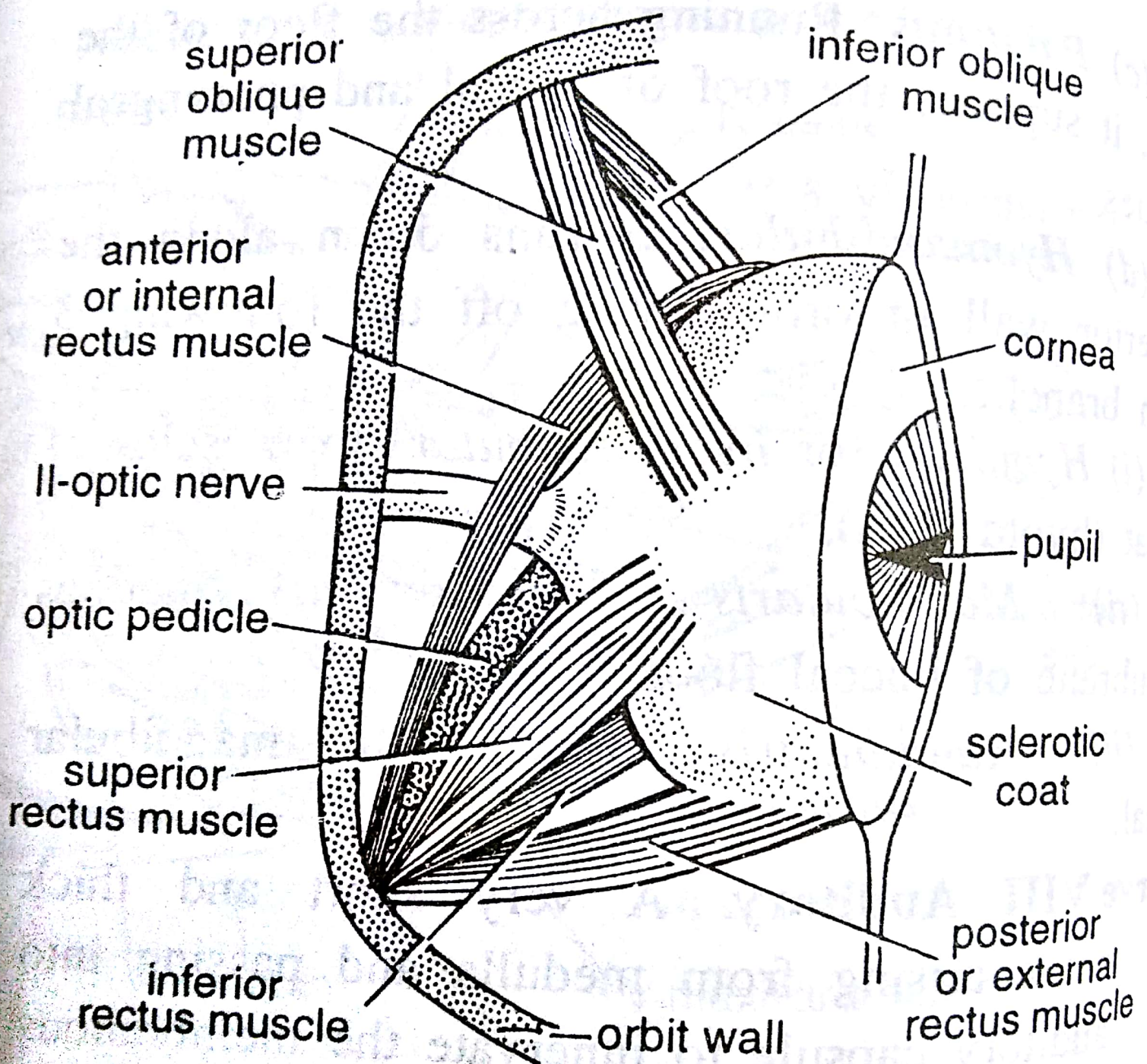

Fig. 25. *Scoliodon*. A dorsal view of right eye to show the eye muscles.

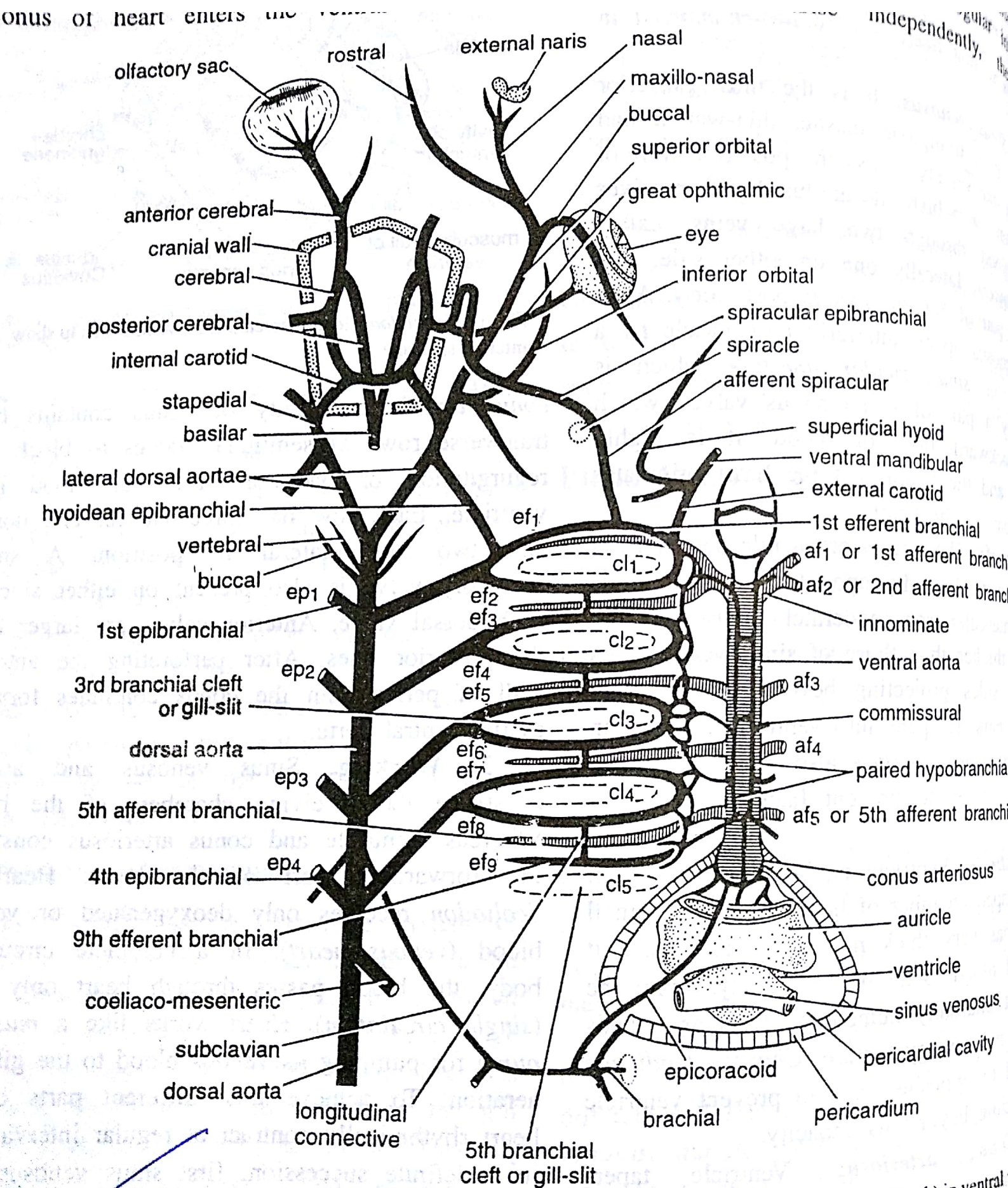

Fig. 19. *Scoliodon*. Arterial system. Afferent arteries (stippled) in dorsal view and efferent arteries (black) in ventral

the mesenteries, called *mesentery*. *Omenta* (singular, *omentum*) (Fig. 9).

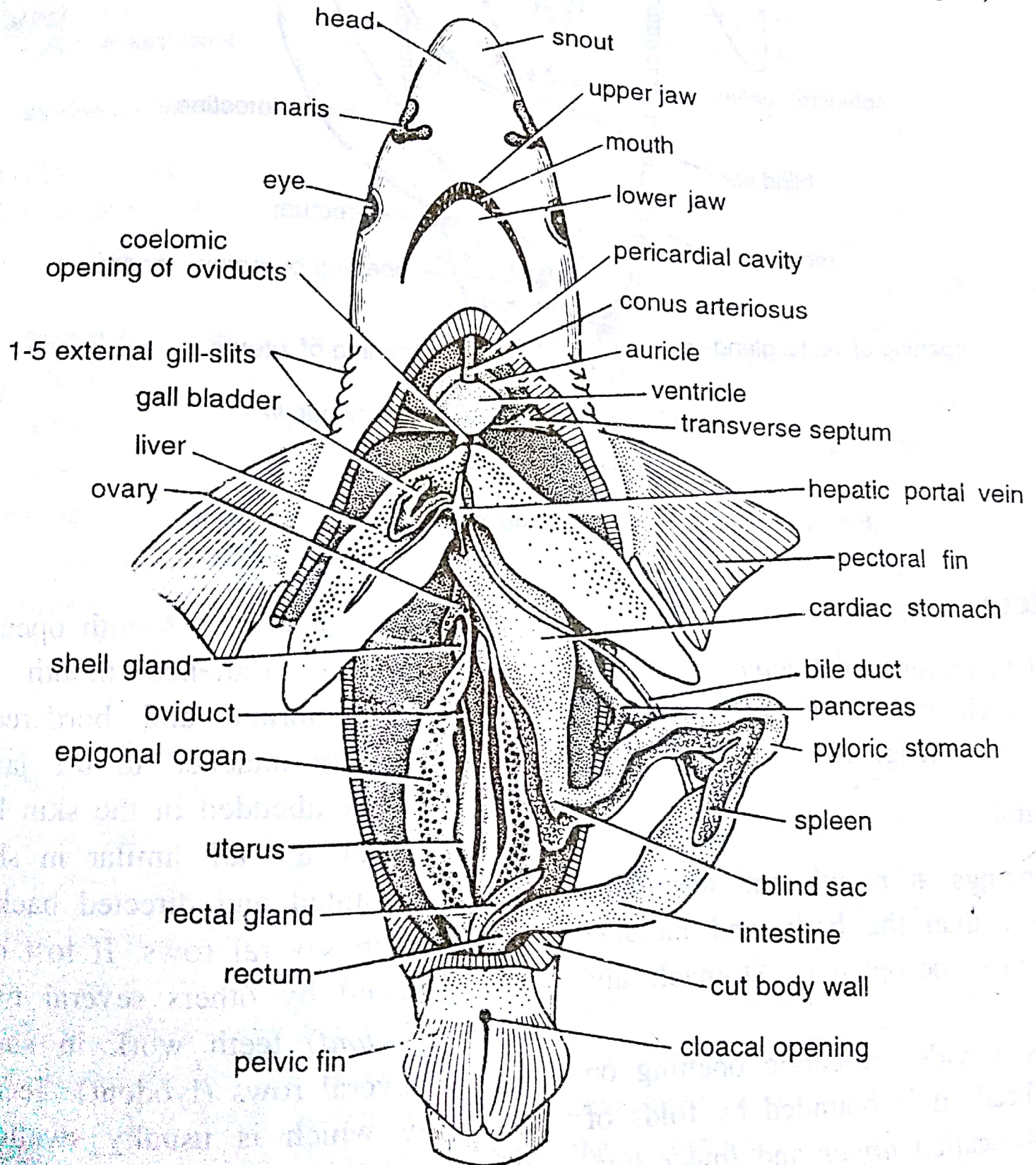

Fig. 9. *Scoliodon*. Dissection in ventral view showing visceral organs of a female dogfish.

Scoliodon

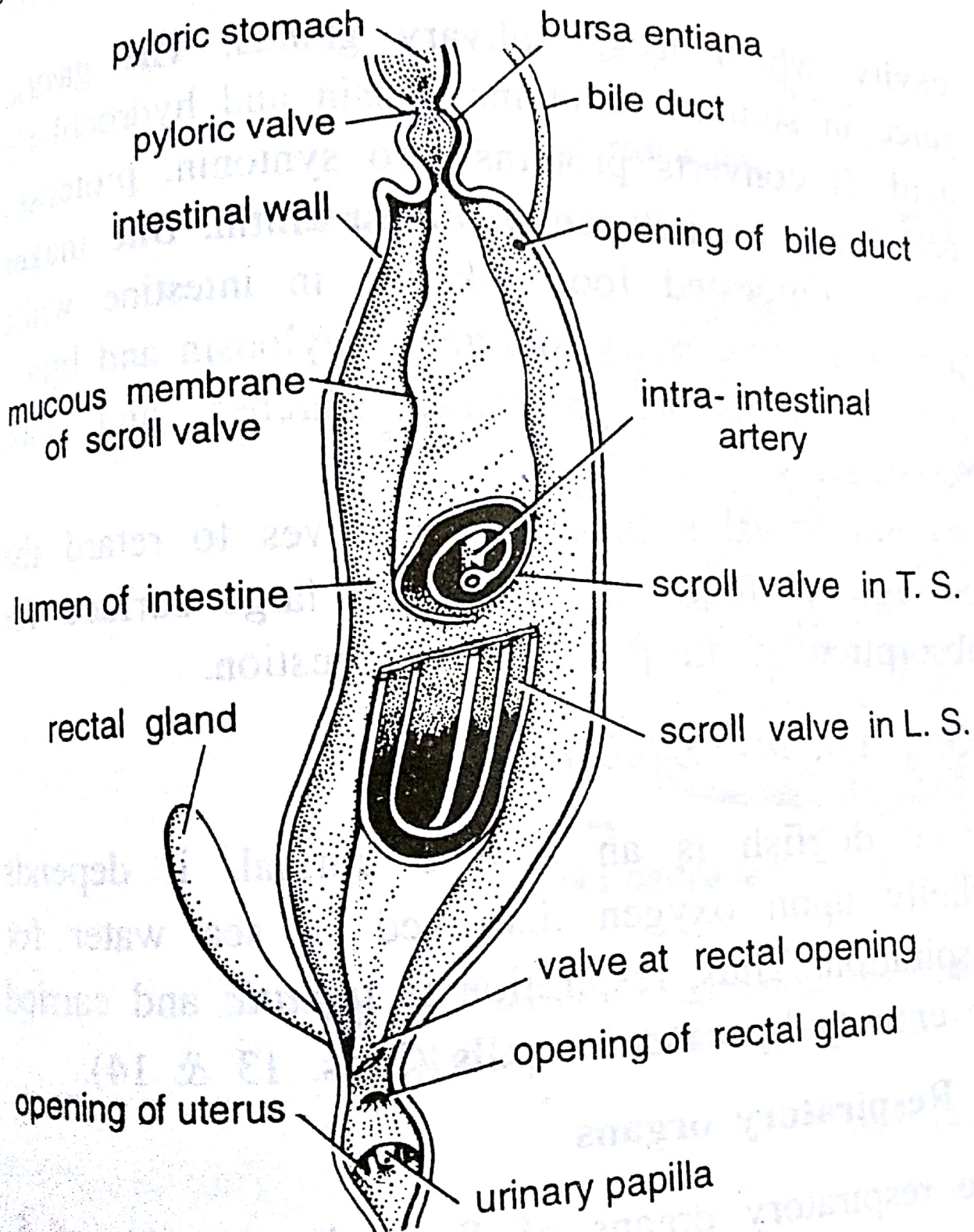

Fig. 11. *Scoliodon*. Intestine cut open to show scroll valve.

Fig. 12. *Scoliodon*. Intestine cut open to show scroll valve.

guarded

circular

lining of

folds like

cardiac

blind